Iranian Journal of Veterinary Science and Technology Vol. 3, No. 1, 2011, 49-56

IJVST

Dirofilaria immitis infection in a Dachshund dog: Diagnosis and Treatment

Mohammad Hossein Razi Jalali^{1*}, Bahman Mosallanejad², Reza Avizeh²

¹Departments of Pathobiology, Faculty of Veterinary Medicine, Shahid Chamran University of Ahvaz, Ahvaz, Iran ²Department of Clinical Sciences, Faculty of Veterinary Medicine, Shahid Chamran University of Ahvaz, Ahvaz, Iran

Received: July 10, 2011

Accepted: October 11, 2011

Abstract

Dirofilaria immitis is a filariid worm which typically lives as adult in the right ventricle of the heart and the pulmonary arteries of the dog, causing the canine heartworm disease. Therapy of *canine dirofilariosis* due to *Dirofilaria immitis* is indicated for dogs suffering from clinical signs of the disease (such as chronic cough). The present paper describes diagnostic and treatment features of a D. immitis affected dog in Ahvaz district, Southwest of Iran. The dog had coughing, tachypnea, labored breathing, panting, hind limb edema, weakness, and exercise intolerance, at the time of referral. Auscultation revealed grade III/VI systolic murmur over the left apex of the heart. Giemsa stained blood smears containing microfilaria was morphologically identified as D. immitis. CBC revealed an inflammatory leukogram and mild anemia. Combined therapy with ivermectin (440 µg/kg as single dose), levamisol (10 mg/kg q 24 h for 10 days) and aspirin (10 mg/kg q 12 h for 10 days), during 2 stages, was effective. The number of microfilaria dropped from 1250±50/ml blood pretreatment to $150\pm10/ml$ (following the first treatment stage, after 10 days) and reached 0 a day after the second treatment. The animal remained negative regarding D. immitis microfilaremia during a follow-up period of 180 days. This record confirms the efficacy of ivermectin with levamisol and aspirin in the treatment of adult heartworm infection in a dog.

Keywords: Dirofilaria immitis, Dog, Ivermectin, Levamisol, Aspirin

^{*}Corresponding author: Mohammad Hossein Razi Jalali Email: mhjalali243@yahoo.com

Introduction

Heartworm disease is caused by Dirofilaria immitis, a parasitic worm that lives as adult in the right side of the dog's heart and large blood vessels leading to the lungs. Heartworms can cause serious cardiopulmonary disease in their hosts. Canine heartworm has become widespread in many parts of the world, and its range continues to expand. Wildlife reservoirs play a role in perpetuation and transmission of this parasite to dogs (Greene, 2006, Lee et al., 2010). Although adult Dirofilaria immitis affects dogs, cats, foxes and other wild mammal. larvae have been reported sporadically in humans from various parts of the world. Most infected dogs do not show any symptoms of the disease for a long time, months or years (Dillon et al., 1995). Signs of the disease develop gradually and may begin with a chronic cough. Sudden death rarely occurs and usually it happens following respiratory distress (Venco, 2004). Cases of ocular dirofilariosis due to D. immitis have been previously recorded in Australia, the United States and Europe (Dantas-Torres et al., 2009). Diagnosis of heartworm infection can be made in dogs by blood test detecting circulating microfilaria or adult antigens but further diagnostic procedures are usually required to determine the severity of disease and the best treatment (Knight, 1995). Tests designed to detect heartworm adult antigens based on ELISA or colloidal gold staining techniques are considered highly specific and cross reactivity with other dog's parasites (i.e. D. repens, Dipetalonema sp.) does not occur (Greene, 2006, Schnyder et al., 2011). It has been said that the treatment of heartworm infection is difficult. Symptomatic therapy includes drugs and measures that can improve cardiopulmonary circulation and lung inflation. Restriction of exercise and, in selected cases, cage rest seems to be the most measure important to improve cardiopulmonary circulation and to reduce pulmonary hypertension (Dillon et al., 1995). Anti-inflammatory doses of glucocorticosteroid (prednisolone 2 mg/kg s.i.d. for four or five days) given at diminishing rate can control pulmonary inflammation and thromboembolism. Diuretics (furosemide 1 mg/kg b.i.d.) are useful to reduce fluid effusions caused by right congestive heart failure. Digoxin may be administered only to control atrial fibrillation. organical The arsenical melarsomine dihydocloride is the only available compound to be used in the adulticide heartworm therapy in dogs. Two intramuscular injections of 2.5 mg/kg 24 h apart is the standard regimen (Greene, 2006). In fact, one administration of melarsomine at dose of 2.5 mg/kg kills about 90% of male worms and 10% of female worms resulting therefore in 50% reduction of the worm burden (Di Sacco and Vezzoni, 1992, Vezzoni et al., 1992). It is now known that macrocyclic lactones have evidence of resistance in D. immitis (Bourguinat et al., 2011). Spontaneous pneumothorax has been reported in a dog secondary to D. immitis infection (Oliveira et al., 2010). Experimental studies have shown ivermectin to have partial adulticidal properties when used continuously for at least 16 months at preventative doses (6-12 mcg/kg/month) and 100% adulticidal efficacy if administered continuously for over 30 months (McCall et al., 2001, Venco et al., 2004). To the authors' knowledge, a few published reports have described treatment and clinical management of canine D. immitis infection. This paper describes diagnostic and treatment features of a naturally infection of D. immitis, in Ahvaz district, Southwest of Iran.

Case history

A 7.5-year-old female spayed Dachshund was referred to the Veterinary Hospital in Ahvaz, Southwest of Iran. On physical examination, the dog showed coughing, tachypnea, labored breathing, panting, hind limb edema, weakness, and exercise intolerance. Respiratory rate was increased of 46 breaths/min and a normal heart rate of 108 beats/min. Auscultation revealed grade III/VI

systolic murmur over the left apex of the heart. Blood sample was examined after concentration (Knott test) for the presence of microfilaria. A microfilarial count was performed from venous blood in EDTA for five times. The blood was mixed in the tube for 5 min by placing on a tube roller, in order to allow equal dispersion of the microfilaria. Thin blood smears were made from 3 µl of blood measured by a micropippete. Smears were stained with Giemsa. The serum sample was separated in vacuum blood tubes by centrifugation at 1000 rpm for 5 min. Serum was examined with a commercial Rapid D. immitis Ag Test kit (Cat No: RB21-03) by Immunochromatography assav (ICA) (Manufactured by Anigen, Animal genetics, Inc., Korea). This kit is a chromatographic immunoassay for the qualitative detection of D. immitis antigen in whole blood, plasma or serum. Sensitivity and specificity of these kits were 95.8 and 99.7%, respectively (according to the manufacturer's instructions). Treatment of the edema was initiated with 2 mg/kg of furosemide and 1 mg/kg of prednisone once a day. Ultrasonographic examination of the heart and abdomen and an electrocardiogram (ECG) were performed. Combined therapy with ivermectin (440 microgram/kg as single dose), levamisol (10 mg/kg q 24 h for 10 days) and aspirin (10 mg/kg q 12 h for 10 days) were performed in the Dachshund dog. Prothrombin activated time (PT) and an partial thromboplastin time (APTT) were evaluated for a possible coagulopathy.

The Anigen Rapid *D. immitis* Ag test kits were used in the present study. Interpretation of test results is at 5-10 min. If a color band appears in the left section of the result window, it means that the test is working properly. This is the control band. If another colored band is appeared in the right section of the result window, it would be the test band. The presence of two colored bands (T and C) indicates a positive result within the result window (according to the manufacturer's instructions).

Results

Microscopical examination of the blood smear revealed microfilaremia with a filarial species. Giemsa stained blood smears was morphologically identified as D. immitis. A modified Knott's test was used for detection of microfilaria (Fig. 1). Serology for D. immitis antigen (Anigen Rapid D. immitis Ag Test Kit) showed positive reaction (Fig. 2). The number of microfilaria dropped from 1250±50/ml blood pre-treatment to 150±10/ml (following the first treatment, after 10 days) and reached 0, one day after the second treatment. A modified Knott's test was negative 24 h post the second treatment when the dog was discharged from hospital. No microfilaria was found in blood. The dog remained negative for D. immitis microfilaremia during a follow-up period of 180 days. Prothrombin time and an activated partial thromboplastin time were within reference range. Six months after the initial treatment, the dog was admitted again. A repeated microfilaria count and modified Knott's test were negative. Thoracic radiograph was normal. There was no evidence of D. immitis worms in related organs. No abnormalities were detected on complete blood count, serum biochemistry panel, thoracic radiographs, abdominal ultrasound and electrocardiogram (Fig. 3).

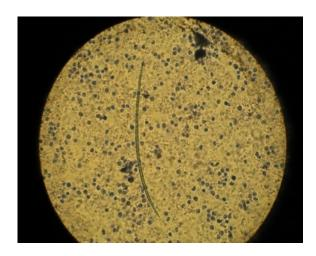

Figure1: Microfilaria of Dirofilaria immitis by Knott test

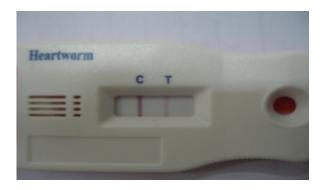

Figure2: Heartworm kit (positive immunochromatography assay)

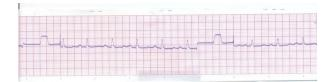

Figure3: Electrocardiogram of the affected dog heart

Discussion

The present record confirmed the efficacy of ivermectin with levamisol and aspirin in the treatment of adult heartworm infection in a dog. It may be supposed that adult D. immitis killed based because no further was microfilaria were seen up to 6 months after the end of the treatment. Disease severity is classified on the basis of clinical signs, history, findings at physical examination, results of laboratory tests, and evaluation of radiographs. Four classes of heartworm disease have been established: subclinical or mildly clinical disease (class 1); moderate disease (class 2); severe disease (class 3); and caval syndrome, a very severe form of the disease (class 4). The treatment protocol in this study followed the producer's recommendations for therapy of moderate (class 2) heartworm disease. It is difficult to define the clinical signs that should be attributed to D. immitis in this dog. Coughing, dyspnea and limb edema found before the anti-filarial treatment recurred several weeks after The treatment. restlessness, respiratory distress and other clinical signs were not observed in our case. Thoracic radiography and electrocardiogram were done to characterize the degree of cardiopulmonary compromise and the severity of heartworm disease. The affected dog was more out door, and was thereby exposed to infectious agents. Therapy of canine *dirofilariosis* is important in order to decrease the risk of infection of other dogs and humans. Anaphylactoid reaction has been reported in a heartworm-infected dog undergoing lung lobectomy (Carter et al., 2011). Previous reports of treatment and clinical management of D. immitis infections are few. It was suggested that doxycycline could impaire D. immitis transmission due to the reduction of microfilaria and also endosymbiotic bacteria in the larvae turning them incapable of completing development once they infect a new host (Rossi et al., 2010). Treatment with ivermectin (6 µg/kg PO weekly) combined with doxycycline (10 mg/kg/day orally from Weeks 0-6, 10-12, 16-18, 22-26 and 28-34) resulted in a significantly faster decrease of circulating microfilaria and higher adulticidal activity compared with either ivermectin or doxycycline alone (Bazzocchi et al., 2008). The covered-rod silicone implant containing 7.3 mg of ivermectin was 100% effective in preventing experimental infection with D. immitis larvae and had been resulted in negative results for heartworm antigen (Cunningham 2006). et al., Oral diethylcarbamazine at 5.5 mg/kg daily for 1 month was used in Nigeria (Kamalu, 1991). Melarsomine (2.5 mg/kg) followed later by ivermectin (50 μ g/kg) were used for treatment of a dog in Italy (Tarello, 2002). An ivermectin/pyrantel chewable formulation was found to be beneficial in the prevention of D. repens infection (Pollono et al., 1998). Otranto et al., (2010) demonstrated that imidaclopride 10% and permethrin 50% preventive treatment against arthropods protects autochthonous and naive beagle dogs against canine vector-borne pathogens. It was suggested that a combination of doxycycline (10 mg/kg/sid for 30 days) and ivermectin-pyrantel (6g/kg of ivermectin +5mg/kg of pyrantel every 15 days for 180 days) was adulticide in dogs with D. immitis. Of 7 dogs that were positive for visualization

of parasites at echocardiography, 6 (85.7%) became negative by day 300. Treatment was well-tolerated by all dogs (Grandi *et al.*, 2010). Microfilaricidal effects of plant extracts (the aqueous extracts of Zingiber officinale) against *Dirofilaria immitis* has been suggested also (Merawin *et al.*, 2010). Imidacloprid plus moxidectin topical solution were effective for the prevention of heartworm disease in dogs (Arther *et al.*, 2005).

In the present case, therapy of ivermectin combined with levamisol and aspirin was effective to clear the D. immitis infection. Although ivermectin and levamisol are commonly used for the treatment of other helminthes infections in dogs, therapy with these drugs for D. immitis infestaion has not been approved for this specific indication. The initial treatment resulted in lowering the number of microfilaria nearly to 90% of their pre-treatment number. and the second treatment eliminated all remaining circulating microfilaria.

Melarsomine hydrochloride is a trivalent arsenical compound used as an adulticide for the treatment of canine heartworm disease. Doramectin has a prolonged activity and plasma half life, in comparison to ivermectin, which is commonly used as a microfilariacidal in dogs with heartworm disease (Greene, 2006, Knight, 1995). Doramectin has been shown to be safe in bitches treated with higher doses of 1 mg/kg (Schnieder et al., 1996). Ivermectin is against *D*. generally used immitis at 0.05 mg/kg (Knight, 1995). Ivermectin was administered at dose 440 µg/kg in the present case.

In order to increase the acceptance of prophylaxis and reduce the likelihood of a false conclusion of prophylactic failure, education of dog owners should focus on the need for an appropriately timed annual heartworm test and the importance of administering the last dose of monthly heartworm preventative after the last possible day of potential transmission (Rohrbach *et al.*, 2011). In conclusion, the combination of ivermectin with levamisol and aspirin has been shown to be effective in clearing of *D. immitis* infection in dogs.

Acknowledgement

We would like to mention the greatly appreciation to Research Council of Shahid Chamran University of Ahvaz for the financial support.

References

- Arther, R.G., Bowman, D.D., Slone, R.L. and Travis, L.E. (2005) Imidacloprid plus moxidectin topical solution for the prevention of heartworm disease (*Dirofiloria immitis*) in dogs. *Parasitology Research* **97**, 76-80.
- Bazzocchi, C., Mortarino, M., Grandi, G., Kramer, L.H., Genchi, C., Bandi, C., Genchi, M., Sacchi, L. and McCall, J.W. (2008) Combined ivermectin and doxycycline treatment has microfilaricidal and adulticidal activity against *Dirofilaria immitis* in experimentally infected dogs. *International Journal for Parasitology* 38,1401-1410.
- Bourguinat, C., Keller, K., Bhan, A., Peregrine, A., Geary, T. and Prichard, R. (2011) Macrocyclic lactone resistance in Dirofilaria immitis. *Veterinary Parasitology* **181**, 388-392.
- Carter, J.E., Chanoit, G. and Kata, C. (2011) Anaphylactoid reaction in a heartworm-infected dog undergoing lung lobectomy. *Journal of the American Veterinary Medical Association* **238**, 1301-1304.
- Cunningham, C.P., Brown, J.M., Jacobson, G.A., Brandon, M.R. and Martinod, S.R. (2006) Evaluation of a coveredrod silicone implant containing ivermectin for long-term prevention of heartworm infection in dogs. *American Journal of Veterinary Research* 67, 1564-1569.
- Dantas-Torres, F., Lia, R.P., Barbuto, M., Casiraghi, M., Crovace, A., Caligiani, L., Genchi, C. and Otranto, D. (2009) Ocular dirofilariosis by Dirofilaria immitis in a dog: first case report from

Europe. *The Journal of Small Animal Practice* **50**, 667-669.

- Dillon, R., Brawner, W.R. and Hanrahan, L. (1995) Influence of number of parasites and exercise on the severity of heartworm disease in dogs. Proceedings of the '95 Heartworm Symposium, American Heartworm Society, Batavia, IL. p 113-120.
- Di Sacco, B. and Vezzoni, A. (1992) Clinical classification of heartworm disease for the purpose of adding objectivity to the assessment of therapeutic efficacy of adulticidal drugs in the field. *Proceedings of the Heartworm Symposium '92, American Heartworm Society*, Batavia. p 209-214.
- Grandi, G., Quintavalla, C., Mavropoulou, A., Genchi, M., Gnudi, G., Bertoni, G. and Kramer, L. (2010) A combination of doxycycline and ivermectin is adulticidal in dogs with naturally acquired heartworm disease (*Dirofilaria immitis*). Veterinary Parasitology **169**, 347-351.
- Greene, C.E. (2006) Infectious Diseases of the Dog and Cat. 3rd edition, W.B. Saunders Co. Philadelphia.
- Kamalu, B.P. (1991) Canine filariasis caused by *Dirofilaria repens* in southeastern Nigeria. *Veterinary Parasitology*, **40**, 335-338.
- Knight, D.H. (1995). Guidelines for diagnosis and management of heartworm (*Dirofilaria immitis*) infection. In: J.D. Bonagura (Ed). Kirk's Current Veterinary Theraphy XII Small Animal Practice. W.B. Saunders Co.
- Lee, A.C., Montgomery, S.P., Theis, J.H., Blagburn, B.L. and Eberhard, M.L. (2010) Public health issues concerning the widespread distribution of canine h e a r t w o r m disease. *Trends in Parasitology* **26**, 168-173.
- McCall, J.W., Guerrero, J., Roberts, R.E., Supakorndej, N., Mansour, A.E., Dzimianski, M.T. and McCall, S.D. (2001). Further evidence of clinical prophylactic (reachback) and adulticidal activity of monthly administration of ivermectin and

pamoate dogs pyrantel in experimentally infected with heartworms. In L. Seward (Ed). Proceedings of the American Heartworm Symposium '01. American Heartworm Society, Batavia, IL. pp 189-200.

- Merawin, L.T., Arifah, A.K., Sani, R.A., Somchit, M.N., Zuraini, A., Ganabadi, S. and Zakaria, Z.A. (2010) Screening of microfilaricidal effects of plant extracts against *Dirofilaria immitis*. *Research in Veterinary Science* **88**, 142-147.
- Oliveira, C., Rademacher, N., David, A., Vasanjee, S. and Gaschen, L. (2010) Spontaneous pneumothorax in a dog secondary to *Dirofilaria immitis* infection. *Journal of Veterinary Diagnostic Investigation* **22**, 991-994.
- Otranto, D., de Caprariis, D., Lia, R.P., Tarallo, V., Lorusso, V., Testini, G., Dantas-Torres, F., Latrofa, S., Diniz, P.P., Mencke, N., Maggi, R.G., Breitschwerdt, E., Capelli, G. and Stanneck, D. (2010) Prevention of endemic canine vector-borne diseases using imidacloprid 10% and permethrin 50% in young dogs: a longitudinal field study. *Veterinary Parasitology* **172**, 323-332.
- Pollono, F., Pollmeier, M. and Rossi, L. (1998). The prevention of Dirofilaria repens infection with ivermectin/pyrantel chewables. *Parassitologia* **40**, 457-459.
- Rohrbach, B.W., Lutzy, A. and Patton, S. (2011) Attributes, knowledge, beliefs, and behaviors relating to prevention of heartworm in dogs among members of a national hunting dog club. *Veterinary Parasitology* **176**, 324-332.
- Rossi, M.I., Paiva, J., Bendas, A., Mendes-de-Almeida, F., Knackfuss, F., Miranda, M., Guerrero, J., Fernandes, O. and Labarthe, N. (2010) Effects of doxycycline on the endosymbiont Wolbachia in Dirofilaria immitis (Leidy, 1856)-naturally infected dogs. *Veterinary Parasitology* **174**, 119-123.
- Schnieder, T., Lechler, M., Epe, C., Kuschfeldt, S. and Stoye, M. (1996)

The efficacy of doramectin on arrested larvae of Ancylostoma caninum in early pregnancy of bitches. *Zentralblatt Veterinarmedizin* **43**, 351-356.

- Schnyder, M., Tanner, I., Webster, P., Barutzki, D. and Deplazes, P. (2011) An ELISA for sensitive and specific detection of circulating antigen of Angiostrongylus vasorum in serum samples of naturally and experimentally infected dogs. *Veterinary Parasitology* **179**, 152-158.
- Tarello, W. (2002) Dermatitis associated with Dirofilaria (Nochtiella) repens microfilariae in dogs from central Italy.

Acta Veterinaria Hungarica 50, 63-78.

- Venco, L., McCall, J.W., Guerrero, J. and Genchi, C. (2004) Efficacy of longterm monthly administration of ivermectin on the progress of naturally acquired heartworm infections in dogs. *Veterinary Parasitology* **124**, 259-268.
- Vezzoni, A., Genchi, C. and Raynaud, J.P. (1992) Adulticide efficacy of RM 340 in dogs with mild and severe natural infections. In: M.D. Soll (Ed). Proceedings of the Heartworm Symposium '92, American Heartworm Society, Batavia, IL. pp 231-240.

IJVST

عفونت ناشی از *دیروفیلاریا ایمیتیس* در یک قلاده سگ داشهوند: تشخیص و درمان

محمد حسين راضي جلالي (*، بهمن مصلي نژاد ، رضا آويزه ۲

^۱ گروه پاتوبیولوژی، دانشکده دامپزشکی، دانشگاه شهید چمران اهواز، اهواز، ایران ^۲ گروه علوم درمانگاهی، دانشکده دامپزشکی، دانشگاه شهید چمران اهواز، اهواز، ایران

پذیرش نهایی: ۹۰/۷/۱۹

دریافت مقاله:۹۰/۴/۱۹

چکیدہ

دیروفی*لاریا ایمیتیس* یک میکروفیلر است که فرم بالغ آن به طور معمول در بطن راست قلب و سرخرگ های تنفسی سگ ها زندگی می کند و می تواند موجب بیماری قلبی در سگ ها گردد. درمان دیروفیلاریوز سگ سانان ناشی از *دیروفیلاریا ایمیتیس* بـرای سـگ هـایی که از علائم بالینی این بیماری رنج می برند (نظیر سرفه مزمن) توصیه می شود. در این مقاله، یافته های تشخیصی و درمانی در یک قلاده سگ مبتلا به عفونت ناشی از *دیروفیلاریا ایمیتیس*، در منطقه اهواز، واقع در جنوب غرب ایران توصیف می شود. سـگ دچـار سـرفه، تـاکی پنه، تنفس صدادار، له له زدن، ادم اندام خلفی، ضعف و عدم تحمل تمرین، به هنگام مراجعه بود. سمع قلب یک مرمر سیستولیک درجه ۲/۶ را در سمت چپ نوک قلب نشان داد. گسترش های خونی حاوی میکروفیلر رنگ آمیزی شده با گیمـسا، از نظر مورفولـوژیکی *دیروفیلاریا ایمیتیس تروفیلاریا ایمیتیس ت*.شخیص داده شـدند. در CBC، لکـوگرام آماسـی و آنمـی خفیـف آشـکار شـد. درمـان ترکیبـی بـا داروهـای آیـورمکتین (۴۰ میکروگرم/کیلوگرم و به صورت تک دوز)، لوامیزول (۱۰ میلی گرم/کیلوگرم، روزانه و به مدت ۱۰ روز) و آسپیرین (۱۰ میلی گـرم/کیلـوگرم/ هر ۱۲ ساعت و به مدت ۱۰ روز)، در طی ۲ مرحله، در بر طرف شدن عفونت در یک قلاده سگ داشهوند، موثر بودند. تعداد میکروفیلرهای خون از ۲۰۵±۲۰۲ (قبل از درمان) به ۲۰د±۱۰/سیده بود (متاقب اولین مرحله درمانی، بعـد از ۱۰ روز) و آسپیرین (۱۰ میلی گـرم/کیلوگرم، خون از دامـدت دروز)، در ملی ۲ مرحله، در بر طرف شدن عفونت در یک قلاده سگ داشهوند، موثر بودند. تعداد میکروفیلرهای مون از دمـدت ۱۱ روز او بل از درمان) به ۲۰د±۱۰/سیده بود (متاقب اولین مرحله درمانی، بعـد از ۱۰ روز) و یـک روز بعـد از دومـین مرحلـه درمانی، به صفر رسید. حیوان از نظر میکروفیلر *دیروفیلاریا ایمیتیس*، در طی یک دوره ۱۰۸ روزه منفی بود. این مطالعه کـارایی آیـورمکتین

واژگان كليدى: ديروفيلاريا /يميتيس، سك، آيورمكتين، لواميزول، آسپيرين